

## Arthroscopic Proximal Humerus Greater Tuberosity Fracture Repair of the Shoulder

- Dr. Chudik regularly performs arthroscopic repair of proximal humerus (shoulder) fractures of the tuberosities. A procedure most commonly performed through open surgery.



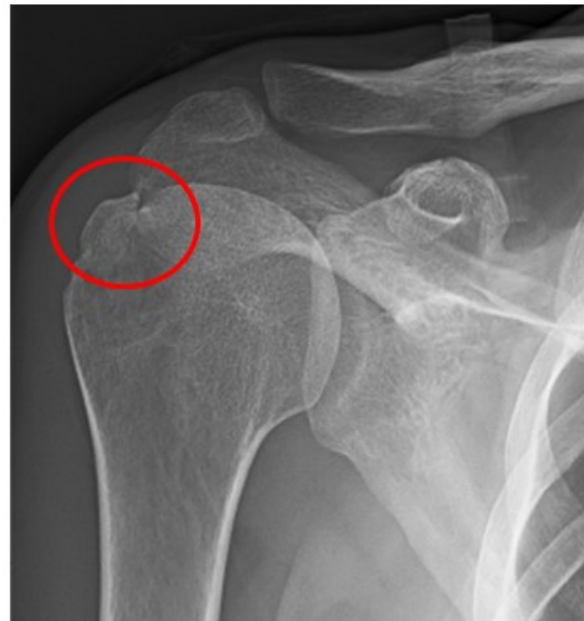

Pre-op X-ray of greater tuberosity fracture



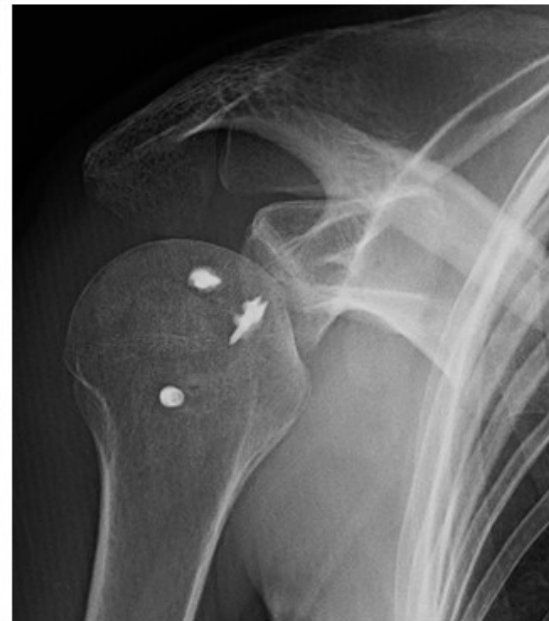

Post-op X-ray of healing fracture with anchors

**STEVEN CHUDIK MD**  

---

---

**SHOULDER, KNEE & SPORTS MEDICINE**